Cureable Cases	
Before Treatment	After Treatment
Psoriasis	
Patient: Nishat khushbu Rahman; Age: 5 Years 6 Months; ID: 12709;	
Disease: Psoriasis	
	
	
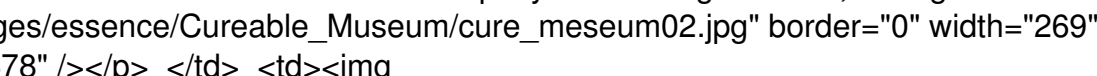

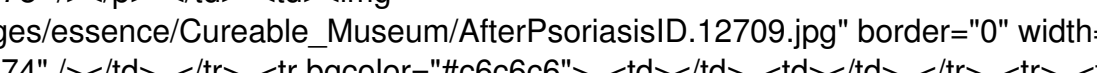

Maxillary Carcinoma	
	
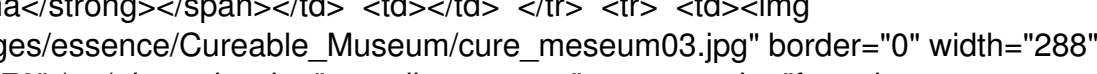

Under Treatment	
Cancer of Cervical Gland	
	
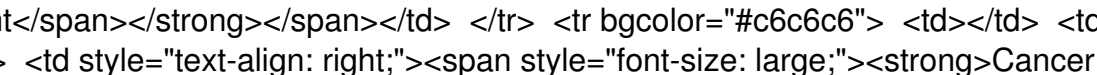

Under Treatment	
Under Treatment	
Under Treatment	
Skin Disease	
	
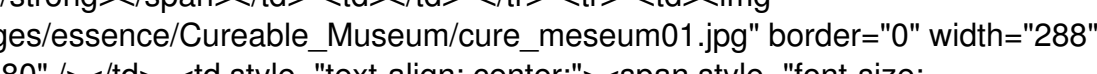

Under Treatment	

Treatment</td> </tr> <tr bgcolor="#c6c6c6"> <td></td> <td></td>
</tr> <tr> <td style="text-align: right;"><span style="font-size:
large;">Cancer_AxillaryGland1</td> <td></td> </tr> <tr> <td></td> <td style="text-align: center;"><span style="font-size:
large;">Under
Treatment</td> </tr> <tr bgcolor="#c6c6c6"> <td></td> <td></td>
</tr> <tr> <td></td> <td></td> </tr> </table>
</td> </tr> <tr> <td> <p
style="text-align: center;">◆</p> </td> </tr> <tr> <td></td> </tr> </table> </td> </tr> <tr>
<td> <p>◆</p> </td> </tr> </table>